

Effect of *Oregano Vulgare* essential oil supplement on growth and histopathological changes of gill and spleen of koi fish (*Cyprinus carpio*) under long-term exposure to naproxen

Naderi I.¹; Mehdipour M.^{1*}; Firozbakhsh F.²; Kazempoor R.³

Received: September 2021

Accepted: November 2021

Abstract

Residues of various pharmaceutical substances in surface waters have raised concerns about the possible adverse effects of these pollutants on aquatic organisms in recent years. The study aimed to investigate the effect of feeding with oregano essential oil (OEO) on reducing the damage of gill and spleen tissues in long-term exposure to the non-steroidal anti-inflammatory drug (NSAID) naproxen (NPX). In this study, 180 koi fish were purchased from the ornamental fish breeding center. After the adaptation period, they were divided into four groups with three replications. Accordingly, two groups were fed with a basic diet (C, NP) and two groups with an OEO diet (OE, OE+NP) for 30 days. Then, NP and OE+NP groups were subjected to long-term poisoning with NPX for 14 days. Growth factors were examined on the 30th day of the test and sampling was done to examine the histopathology of the spleen and gills on the 30th, 37th, and 44th days. The results showed that feeding with OEO increased the growth performance of fish (P < 0.05) Also, the results of gill pathology examination showed apical hyperplasia, basal membrane hyperplasia, infiltration of blood cells, shortening of the secondary lamellae, protrusion of the epithelium, swelling of squamous cells, fusion of secondary lamellae, and aneurysm, which were reduced in OE+NP treatment. Examination of spleen tissue showed hyperemia, necrosis, vacuolization, hemosiderin, Dilation of sinusoid, and accumulation of melanoma macrophages due to exposure to NPX. Also, the number of side effects decreased in OE+NP treatment. Therefore, the use of this food supplement improves the growth and physiological performance of fish in waters with medicinal pollutants.

Keywords: Oregano, Naproxen, Gill, Spleen, Koi fish

¹⁻Department of Veterinary, Garmsar Branch, Islamic Azad University, Garmsar, Iran

²⁻Department of Fisheries, Faculty of Animal Science and Fisheries, Sari Agricultural Sciences and Natural Resources University (SANRU), Sari, Iran

³⁻Department of Biology, Roudehen Branch, Islamic Azad University, Roudehen, Iran.

^{*}Corresponding author's Email: m.mehdipour@iau-garmsar.ac.ir

Introduction

During the past years, water pollution with pharmaceutical compounds has attracted a lot of attention due to the increase in consumption and incomplete removal of drugs during wastewater treatment. The amount of human and drugs veterinary has reached а significant level in surface water. sewage treatment plants. and groundwater (Li, 2014; Comber et al., 2018). Nonsteroidal anti-inflammatory drugs (NSAID) are among the drugs that are widely used in medicine and veterinary medicine. These drugs are commonly used due to their relatively low cost, high efficacy, and lack of suitable alternatives (Whitfield-Cargile et al., 2016). Naproxen (NPX) is one of the pharmaceutical compounds belonging to NSAID drugs that are frequently detected in aquatic environments around the world (Xu et al., 2019). Although pharmaceutical compounds are often detected in small amounts, chronic exposure to these compounds can cause many side effects such as reduced growth and weakened immunity in aquatic animals (Zenker et al., 2014; Fabbri and Franzellitti, 2016; Ebele et al., 2017).

In recent years, the decrease in availability and increase in the price of fish feed has led to the development of research to find alternative sources to have profitable and sustainable aquaculture (FAO, 2018; Slater *et al.*, 2018). This relationship of plant products has been suggested as an alternative to expensive diets in aquatic feed due to their low cost, availability, and high protein (Gatlin *et al.*, 2007; Olsen and Hasan, 2012; Kazempoor *et al.*, 2022). Also, herbal food supplements improve metabolic and physiological functions and stimulate the activity of the immune system components of aquatic animals (Rao *et al.*, 2006; Sahu *et al.*, 2007; Ardó *et al.*, 2008).

Oregano (Origanum vulgare) belongs to the Lamiaceae family, which is widely distributed throughout the Mediterranean region and Asia (Blahova et al., 2020). T The main compounds of this plant include carvacrol (as the main component, 40-70% depending on the origin). flavonoids such as naringin, and phenolic compounds (Petrovici et al., 2020). So far, extensive studies have been conducted on the effects of oregano essential oil (OEO) in different studies species, but few have investigated the effects of this plant's extract on aquatic animals (Rashidian et al., 2021).

Ornamental fish trade as pets is an important source of income for many countries (Saxby et al., 2010; Ploeg, 2013). Koi fish (Cyprinus carpio) belongs to the Cyprinidae family and is one of the ornamental fish with very high commercial value in the world. This fish is used all over the world (especially in China and Japan) due to its high adaptability, easy breeding, and unique beauty for personal entertainment competitive or performances (Luo et al., 2021).

The high mortality rate in the ornamental fish trade (between 2-73%)

is due to the high stress of breeding and annual transportation, which causes significant economic losses to breeders The statistics (Ploeg, 2007). of casualties in this industry show the necessity of using efficient strategies to improve physiological performance and increase the survival rate of fish. In this study, the effects of feeding with OEO on the growth performance and histological changes of gill and spleen of koi fish under long-term exposure to NPX were investigated.

Materials and methods

Experimental design

In this experiment, 180 pieces of koi fish (average weight 5±1 grams and average standard length 6 ± 1 cm) were purchased from the ornamental fish breeding center located in Sari city and transferred to the laboratory. At first, the fish were kept in fiberglass tanks for two weeks for adaptation. During this period, they were fed daily based on 5% of body weight (twice a day) with commercial feed. The hours of darkness: and light were 12:12 during the adaptation period. No fish deaths were reported during the adaptation period. The fish in 12 tanks (containing 15 liters of water) were divided into four groups with three replications (15 fish in each tank) after an adaptation period. The experiment was done in 4 groups with three replications. The fishes were fed two diets of commercial feed (C, NP) and OEO (OE, OE+NP) for 30 days and then exposed to longwith term poisoning NPX drug (OE+NP, NP) for 14 days. Fish were

fed twice a day at 9 and 16 hours based on 5% of body weight and additional food was collected from the water surface 2 hours after feeding. 30% of the water in the tanks was replaced with fresh water daily.

Food preparation

The essential oil used was prepared by Pars Ayman Daru Company (Tehran, in this experiment. Iran) The preparation of a diet containing OEO was based on the method of El-Hawarry et al. (2018) with a ratio of 2 ml of essential oil per kilogram of commercial feed. This essential oil was sprayed on the commercial feed (basic diet) daily and before each feeding and then it was fed to the fish.

Exposure to NPX

Naproxen powder was obtained from Razak Pharmaceutical Company (Tehran, Iran). Poisoning with NPX was performed according to OECD guideline No. 204 (OECD, 1984). For this purpose, NP and OE+NP groups were exposed to 100 mg/L of NPX (1.5 g per tank) on days 30 to 44 of the experiment. 70% of the water in the tanks was replaced with fresh water daily to add NPX to the tanks. The drug powder was dissolved in 10 mL of distilled water and added to the tank water. Then it was mixed with a plastic rod. During the poisoning period, feeding with both diets continued with the pre-poisoning process.

Sampling

Sampling was done to check fish growth on days 0 and 30 (five fish from each treatment). Also, sampling was done to check the pathology of gill and spleen tissues on the 30th, 37th, and 44th days of the experiment. Three fish were selected from each treatment at each sampling time. The gill and spleen of the fish were placed in 10% formalin. Formalin was changed 24 hours after

sampling to complete the fixation of the samples.

Growth performance

At the end of the feeding period (day 30), weight gain (WG), weight gain percentage (WG %), and specific growth rate (SGR) were calculated based on the following formulas (Abdel-Latif *et al.*, 2020).

Weight gain (WG) (g) =Final weight-Initial weight Weight gain % (WG%) = 100 (Final weight-Initial weight)/ Initial weight Specific Growth Rate (SGR) = 100 [Ln Final weight (g) –Ln Initial weight (g)] /time in days

Histopathological examination

Histological examinations were performed based on the method of Alavinezhad et al. (2021). Briefly, after dehydrating by alcoholic solution and cleaning with xylene, the samples were placed in paraffin. Then tissue sections with a diameter of 5 µm were prepared using a microtome. Staining was done with the hematoxylin-eosin (HandE) Finally, method. the prepared histological slides were examined by optical microscope (Olympus BX51; Olympus, Tokyo, Japan) to evaluate pathological features.

Data analysis

The normality of the data was determined by the Kolmogorov-Smirnov test and the paired t-test at 5 % was then employed to compare means and the relation between the measured factors. Significant differences between treatments were considered by one-way analysis of variance (One-way ANOVA). Duncan's test was used at a significant level of 0.05 to compare means. Statistical analyzes were performed by SPSS 21 and Excel 2013 software.

Results

Growth performance

The results of growth parameters are shown in Table 1. Based on the obtained results. there was no significant difference in the initial weight of the fish (p>0.05). After 30 days of feeding, final weight, WG, WG%, and SGR showed a significant increase in OE and OE+NP groups compared to C and NP groups (p < 0.05), while there was no significant difference between group C and NP and also between group OE and OE+NP (*p*>0.05).

Growth Parameters	experimental group			
	С	OE	OE+NP	NP
Initial weight (mg)	5.06±0.11 a	5.15±0.1 a	5.05±0.23 a	5.14±0.09 a
Final weight (mg)	8.89±0.16 b	11.79±0.21 a	11.91±0.22 a	8.84±0.2 b
WG	3.83±0.2 b	6.65±0.17 a	6.86±0.19 a	3.7±0.28 b
SGR%	75.97±5.03 b	129.18±3.68 a	136.52±9.15 a	72.25±6.84 b
WG%	1.88±0.1 b	2.76±0.05 a	2.86±0.13 a	1.77±0.53 b

 Table 1: Comparison (Mean±SE) of koi fish (Cyprinus carpio) growth parameters (WG: Weight Gain; SGR: Specific Growth Rate) in four experimental groups

Different lowercase letters in each row indicate significant differences between treatments (p < 0.05).

Gill histopathology

The results of gill histopathology in koi

fish are shown in Figure 1. Based on

obtained results, the fish in group C had normal and healthy gills.

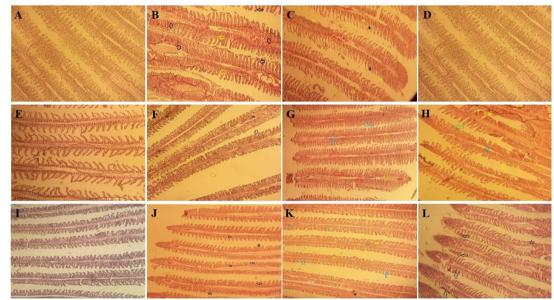

Figure 1: The effect of OE feeding and NPX poisoning on koi fish gill tissue on different days (400x). Pictures A to D are related to the 30th day, pictures E to H are related to the 37th day, and pictures I to L are related to the 44th day. A: C treatment day 30 (normal tissue). B: OE treatment on day 30 (black arrow: apical hyperplasia, yellow arrow: basal membrane hyperplasia, hexagon: blood cell infiltration). C: OE+NP treatment on day 30 (yellow arrow: primary hyperplasia, black star: Squamous cells, hexagon: fusion of secondary lamellae). D: NP treatment on day 30 (normal tissue). E: C treatment on day 37 (normal tissue). F: OE treatment on day 37 (black arrow: apical hyperplasia, vellow arrow: basal membrane hyperplasia, black star: blood cell infiltration, yellow star: edema). G: OE+NP treatment on day 37 (blue arrow: fusion of secondary lamellae, yellow arrow: blood cell infiltration, red arrow: primary hyperplasia). H: NP treatment on day 37 (yellow arrow: epithelial protrusion, green arrow: apical hyperplasia, blue arrow: basal membrane hyperplasia, yellow circle: aneurysm, red star: fusion of secondary lamellae, hexagon: shortening of the secondary lamellae). I: treatment C day 44 (normal tissue). J: OE treatment on day 44 (arrow: edema, black star: fusion of the secondary lamellae, yellow star: blood cell infiltration, hexagon: basal membrane hyperplasia). K: OE+NP treatment on day 44 (white arrow: shortening of the secondary lamellae, blue arrow: basal membrane hyperplasia, star: attachment of secondary lamellae, hexagon: blood cells infiltration). L: NP treatment on day 44 (black arrow: apical hyperplasia, yellow arrow: basal membrane hyperplasia, star: shortening of the secondary lamellae).

The most observed complications were in OE+NP and NP, which included apical hyperplasia, basal membrane hyperplasia, infiltration of blood cells, shortening of the secondary lamellae, protrusion of the epithelium, swelling of squamous cells, fusion of secondary lamellae, and aneurysm. The most destructive effect was observed in NP treatment on days 37 and 44, which included the protrusion of the basal epithelium, membrane hyperplasia, infiltration of blood cells, and fusion of secondary lamellae. These complications were less destructive in OE+NP treatment.

Spleen histopathology

The results of spleen histopathology in koi fish are shown in Figure 2.

According to the obtained results, the spleen tissue in all groups was normal on day 30 and no changes were observed. The fish in the control treatment had normal and healthy spleen tissue on the 37th and 44th days of the experiment. The most observed complications in OE+NP and NP included hyperemia, necrosis. vacuolation, hemosiderin, Dilation of sinusoid, and accumulation of melanomacrophages. The most destructive effect in the NP group on days 37 and 44 included complications such as Dilation of sinusoid, hemosiderin. accumulation of melano-macrophages, hyperemia, necrosis, and vacuolation. These complications were observed to a lesser extent in OE+NP treatment.

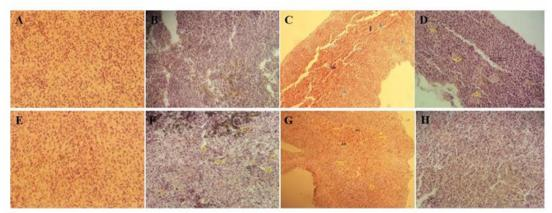

Figure 2: The effect of OE feeding and NPX poisoning on koi fish spleen tissue on different days (400x). Pictures A to D are related to the 37th day and pictures E to H are related to the 44th day. A: C treatment on day 37 (normal tissue). B: OE treatment on day 37 (normal tissue). C: OE + NP treatment on day 37 (white arrow: Dilation of sinusoid, black arrow: hemosiderin, blue star: necrosis). D: NP treatment on day 37 (black arrow: Dilation of sinusoid, yellow star: necrosis). E: C treatment on day 44 (normal tissue). F: OE treatment on day 44 (black arrow: hyperemia, yellow arrow: macrophage, black star: necrosis, yellow star: vacuolation). G: OE + NP treatment on day 44 (black arrow: black arrow: vacuolation, yellow arrow: necrosis). H: NP treatment on day 44 (black arrow: Dilation of sinusoid, white arrow: necrosis, white star: vacuolation).

Discussion

Nowadays, the use of phytobiotics as a functional diet in fish has become

important due to the improvement of growth, health status, immune responses, and protection against diseases (Kazempoor et al., 2022). The results showed that feeding with OEO improved the growth performance of fish. In similar studies, Rashidian et al. (2021) and Abdel-Latif *et al.* (2020)reported improved growth performance in fish fed with OEO. However, more research is needed to identify the action mechanisms of OEO on fish growth. Rashidian et al. (2021) suggested that the high levels of polyphenols and flavonoids in OEO probably cause positive effects. The effects of growth stimulation in groups fed with OEO can be caused by the improvement of taste, which leads to a subsequent increase in the level of feed consumption (Abdel-Latif and Khalil, 2014). Synergistic effects between carvacrol and thymol are effective on fish health, secretion of digestive enzymes (such as protease, lipase, and amylase), and improvement of digestive activity and intestinal microbial population (Zheng et al., 2009: Puvača et al.. 2013: Radhakrishnan et al., 2015; Ran et al., 2016; Zhang et al., 2020).

The results of gill tissue in fish fed with OEO showed a mild level of hyperplasia, blood cell infiltration, and fusion of secondary lamellae. Soares et al. (2017)reported changes in hyperplasia, the fusion of lamellae epithelium, and dilation of blood vessels caused by the use of the of Vervain essential oil (Lippia sidoides) in black pacu (Colossoma *macropomum*), which is consistent with the results of this study. Changes such as hyperplasia and hypertrophy of epithelial cells and fusion of some

secondary lamellae defense are mechanisms that generally lead to an increase in the distance between the external environment and the blood. These mechanisms act as a barrier to preventing the entry of pollutants (Mallatt, 1985; Poleksic and Mitrovic-Tutundizc, 1994; Fernandes, 2003; and Laurén Wails. 2018). The of observation hyperplasia and integration of secondary lamellae shows the positive performance of feeding with OEO in improving the defense mechanism of fish gills.

The gill is the organ that has the most contact with polluted water in fish, and toxic substances in the environment cause changes in its vital functions and morphological structure (Poleksić and Mitrovic-Tutundzic, 1994). In this exposure to NPX study. caused significant damage to the gill tissue. Hoeger et al. (2005) and Mehinto et al. (2010) have investigated the adverse effects of exposure to NSAID drugs on gill tissue in fish. Gröner et al. (2017) reported that diclofenac poisoning in rainbow trout led to epithelial lift and hyperplasia in the gill tissue, which is consistent with the results of this study. A relatively severe occurrence of epithelial lift due to intoxication with the NSAID diclofenac has been reported in other studies (Schwaiger et al., 2004; Triebskorn et al., 2004). Mohebi Derakhsh et al. (2020) reported that diclofenac caused epithelial hyperplasia, clubbing, the fusion of lamellae, and increased mucous cells in the gill tissue of carp. Based on the results of Mohebi Derakhsh et al.

(2020), diclofenac caused vasodilation and the accumulation of blood cells in the gill tissue of carp fish. These histopathological changes were also observed in koi fish as a result of NPX poisoning. Epithelial lift indicates a disturbance in osmotic regulation due to damage to the epithelium (Wood, 2017). Fusion and hyperplasia occur due to the increase of mitotic divisions in the gill epithelial layers (Karlsson et al., 1985), which is a common event in chronic exposure of fish to lethal external compounds (Mallatt, 1985; Wood, 2017). The proliferation of epithelial cells in combination with the proliferation of chloride cells and mucous cells is an adaptive mechanism to reduce absorption by increasing the blood and water diffusion distance (Wood, 2017). Also, the accumulation of red blood cells in the secondary lamellae is due to the destruction of capillary pillar cells (Hadi and Alwan, 2012).

Based on the obtained results. exposure to NPX caused hyperemia, necrosis. vacuolation. hemosiderin, Dilation of sinusoid, and accumulation of melano-macrophages in the fish spleen. Other studies have not reported tissue damage in the fish spleen due to NSAID poisoning. Tan et al. (2013) stated that they reported that the simultaneous use of sunitinib and diclofenac leads to congestion, hyperplasia, and signs of extramedullary hematopoiesis in the spleen tissue. Liu et al. (2021) reported that tilapia poisoning with NPX does not cause the accumulation of this drug in the spleen tissue. Also, Schwaiger et al. (2004)stated that long-term diclofenac poisoning did not cause any tissue damage in the spleen organ of rainbow trout. The difference in results can be caused by several factors such as fish species, environmental conditions, duration of poisoning, amount, and type of drug used. In addition, spleen damage is attributed to liver portal vein dysfunction (O'Brien et al., 2004). Therefore, the liver is the main organ in detoxification, and poisoning with NPX drugs can cause malfunction and serious damage to the spleen tissue of fish.

Conclusion

Generally, the obtained results showed that feeding with OEO led to the improvement of growth and physiological performance of fish exposed to NPX by reducing the damage to gill and spleen tissues. Therefore, it is recommended to use this food supplement in waters contaminated with pharmaceutical pollutants to prevent damage to farmed fish. It is also recommended to investigate factors involved in improving growth performance due to feeding with OEO, such as the activity of digestive enzymes and intestinal microbial population, and the effect of NPX poisoning on tissue and liver enzymes during future studies.

Funding information

This research did not receive any specific grant from funding agencies in

Acknowledgements

We thank Dr. Seyedeh Shiva Alavinejad, Department of Aquatic Health and Diseases, Faculty of Veterinary Medicine, University of Tehran, for her assistance in the field.

References

Abdel-Latif, H.M. and Khalil, R.H., 2014. **Evaluation** of two phytobiotics, Spirulina platensis and Origanum vulgare extract on growth, serum antioxidant activities and resistance Nile of tilapia (Oreochromis niloticus) to pathogenic Vibrio alginolyticus. International

Journal of Fisheries and Aquatic Stu dies, 250, 250-255.

- Abdel-Latif, H.M., Abdel-Tawwab, M., Khafaga, A.F. and Dawood, M.A., 2020. Dietary oregano essential oil improved the growth performance via enhancing the intestinal morphometry and hepatorenal functions of common carp (*Cyprinus carpio* L.) fingerlings. *Aquaculture*, 526, 735432. Doi: 10.1016/j.fsi.2020.05.056.
- Alavinezhad, S.S., Kazempoor, R., Ghorbanzadeh, A. and Gharekhani, A., 2021. Isolation of Aeromonas hydrophila and Evaluation of Its Pathological Effects on Koi Fish (Cyprinus carpio). Iranian Journal of Medical Microbiology, 15. 465-476. Doi:10.30699/ijmm.15.4.465

- Ardó, L., Yin, G., Xu, P., Váradi, L.,
 Szigeti, G., Jeney, Z. and Jeney,
 G., 2008. Chinese herbs (Astragalus membranaceus and Lonicera japonica) and boron enhance the non-specific immune response of Nile tilapia (Oreochromis niloticus) and resistance against Aeromonas hydrophila. Aquaculture, 275, 26-33. Doi: 1016/j.aquaculture.2007.12.022
- Blahova, J., Cocilovo, C., Plhalova,
 L., Svobodova, Z. and Faggio, C.,
 2020. Embryotoxicity of atrazine and its degradation products to early life stages of zebrafish (*Danio rerio*). *Environmental Toxicology and Pharmacology*, 77, 103370. Doi: 10.1016/j.etap.2020.103370.
- Comber, S., Gardner, M., Sörme, P., Leverett, D. and Ellor, B., 2018. Active pharmaceutical ingredients entering the aquatic environment from wastewater treatment works: a cause for concern?. *Science of the Total Environment*, 613, 538-547. Doi: 0.1016/j.scitotenv.2017.09.101.
- Ebele, A.J., Abdallah, M.A.E. and Harrad, S., 2017. Pharmaceuticals and personal care products (PPCPs) in the freshwater aquatic environment. *Emerging Contaminants*, 3, 1-16. Doi:

10.1016/j.emcon.2016.12.004

El-Hawarry, W.N., Mohamed, R.A. Ibrahim, and S.A., 2018. Collaborating effects of rearing density and oregano oil supplementation on growth, behavioral and stress response of (Oreochromis Nile tilapia niloticus). The Egyptian Journal of *Aquatic Research, 42,* 173-178. Doi: 10.1016/j.ejar.2018.06.008

- Fabbri, E. and Franzellitti, S., 2016.Human pharmaceuticals in themarine environment: focus onexposure and biological effects inanimalspecies. EnvironmentalToxicology and Chemistry, 35, 799-812. Doi: 10.1002/etc.3131.
- FAO., 2018. The state of world fisheries and aquaculture 2018— Meeting the sustainable development goals. Rome, Italy: The Food and Agricultural Organization of the United Nations.
- Fernandes, M.N., 2003. Environmental pollution and fish gill morphology. *Fish Adaptation*, 203-231.
- Gatlin III, D.M., Barrows, F.T., **P.**, Dabrowski, K., Brown, Gavlord. **T.G.**, Hardy. **R.W.** Herman, E., Hu, G., Krogdahl, Å., Nelson, R. and Overturf, K., 2007. Expanding the utilization of sustainable plant products in aquafeeds: a review. Aquaculture Research. 38. 551-579. Doi: 10.1111/j.1365-2109.2007.01704.x
- Gröner, F., Höhne, C., Kleiner, W. and Kloas, W., 2017. Chronic diclofenac exposure affects gill integrity and pituitary gene expression and displays estrogenic activity in nile tilapia (Oreochromis niloticus). *Chemosphere*, *166*, pp.473-481. Doi: 10.1016/j.chemosphere.2016.09.116.
- Hadi, A.A. and Alwan, S.F., 2012. Histopathological changes in gills, liver and kidney of fresh water fish, Tilapia zillii, exposed to

aluminum. International Journal of Pharmacy and Life Sciences, 3, 2071-2081.

- Hoeger, B., Köllner, B., Dietrich,
 D.R. and Hitzfeld, B., 2005. Waterborne diclofenac affects kidney and gill integrity and selected immune parameters in brown trout (*Salmo trutta* f. fario). *Aquatic Toxicology*, 75, 53-64. Doi: 10.1016/j.aquatox.2005.07.006.
- Karlsson-Norrgren, L., Runn, P., Haux, C. and Förlin, L., 1985. Cadmium-induced changes in gill morphology of zebrafish, Brachydanio rerio (Hamilton– Buchanan), and rainbow trout, *Salmo gairdneri* Richardson. *Journal of Fish Biology*, 27, 81-95. Doi: 10.1111/j.1095-8649.1985.tb04011.x
- Kazempoor, R., Alavinezhad, S.S.,
 Pargari, M.M., Shakeri, Y.S. and
 Haghighi, M.M., 2022. A Review
 on the Application of Phytogenics as
 Feed Additives for Aquatic Animals.
 International Journal of Aquatic
 Research, 2, 46-78.
 Doi:10.52547/injoar.2.2.46
- Laurén, D.J. and Wails, D., 2018. Liver structural alterations accompanying chronic toxicity in fishes: potential biomarkers of exposure. In Biomarkers of Environmental Contamination, 17-57. Doi: 10.1201/9781351070263-4
- Li, W.C., 2014. Occurrence, sources, and fate of pharmaceuticals in aquatic environment and soil. *Environmental Pollution*, 187, 193-201. Doi:

10.1016/j.envpol.2014.01.015

- Luo, X.L., Rauan, A., Xing, J.X., Sun, J., Wu, W.Y. and Ji, H., 2021. Influence of dietary Se supplementation on aquaponic system: Focusing on the growth performance, ornamental features and health status of Koi carp (Cyprinus carpio var. Koi). lettuce production of (Lactuca sativa) and water quality. Aquaculture Research, 52, 505-517. Doi: 10.1111/are.14909
- Mallatt, J., 1985. Fish gill structural changes induced by toxicants and other irritants: a statistical review. *Canadian Journal of Fisheries and Aquatic Sciences*, 42, 630-648. Doi: 10.1139/f85-083
- Mehinto, A.C., Hill, E.M. and Tyler, C.R., 2010. Uptake and biological effects of environmentally relevant concentrations of the nonsteroidal anti-inflammatory pharmaceutical diclofenac in rainbow trout (Oncorhynchus mykiss). Environmental Science and Technology, 44, 2176-2182. Doi: 10.1021/es903702m
- Mohebi Derakhsh, P., Mashinchian Moradi, A., Sharifpour, I. and Jamili, S., 2020. Toxic effects of diclofenac on gills, liver and kidney of *Cyprinus carpio* (Linnaeus, 1758). *Iranian Journal of Fisheries Sciences*, 19, 735-747. Doi: 10.22092/ijfs.2018.119517.
- O'Brien, R.T., Waller III, K.R. and Osgood, T.L., 2004. Sonographic features of drug-induced splenic congestion. *Veterinary* Radiology

and Ultrasound, 45, 225-227. Doi: 10.1111/j.1740-8261.2004.04039.x.

- OECD, Test No. 204: Fish, Prolonged Toxicity Test: 14-Day Study, OECD Guidelines for the Testing of Chemicals, Section 2, OECD Publishing, Paris, 1984. http://dx.doi.org/10.1787/978926406 9985-en.
- Olsen, R.L. and Hasan, M.R., 2012. A limited supply of fishmeal: Impact on future increases in global aquaculture production. *Trends in Food Science and Technology*, 27, 120-128. Doi: 10.1016/j.tifs.2012.06.003
- Petrovici, A., Strungaru, S.A., Nicoara, M., Robea, M.A., Solcan, C. and Faggio, C., 2020. Toxicity of deltamethrin to zebrafish gonads revealed by cellular biomarkers. *Journal of Marine Science and Engineering*, 8, 73. Doi: 10.3390/jmse8020073
- **Ploeg, A., 2007.** Facts on mortality with shipments of ornamental fish. *International transport of live fish in the ornamental aquatic industry, 126,* 115-122.
- Ploeg, A., 2013. Trade-the status of the ornamental aquatic industry. Ornamental Fish International, 72, 11-13.
- Poleksić, V. and Mitrović-Tutundžić, V., 1994. Fish gills as a monitor of sublethal and chronic effects of pollution. Sublethal and chronic effects of pollutants on freshwater fish, pp.339-352.
- Puvača, N., Stanaćev, V., Glamočić, D., Lević, J., Perić, L. and Milić,

D., 2013. Beneficial effects of phytoadditives in broiler nutrition. *World's Poultry Science Journal*, 69, 27-34.
Doi: 10.1017/S0043933913000032

- Radhakrishnan. S., Saravana Bhavan. **P..** Seenivasan. **C..** Muralisankar, T. and Shanthi, R., 2015. Effects of native medicinal herbs (Alternanthera sessilis. Eclipta alba and Cissus quadrangularis) growth on performance, digestive enzymes and biochemical constituents of the monsoon river prawn Μ acrobrachium malcolmsonii. Aquaculture Nutrition, 21, 496-506. Doi: 10.1111/anu.12180
- Ran, C., Hu, J., Liu, W., Liu, Z., He,
 S., Dan, B.C.T., Diem, N.N., Ooi,
 E.L. and Zhou, Z., 2016. Thymol and carvacrol affect hybrid tilapia through the combination of direct stimulation and an intestinal microbiota-mediated effect: insights from a germ-free zebrafish model. *The Journal of Nutrition*, 146, 1132-1140. Doi: 10.3945/jn.115.229377
- Rao, Y.V., Das, B.K., Jyotyrmayee, P. and Chakrabarti, R., 2006. Effect of Achyranthes aspera on the immunity and survival of *Labeo rohita* infected with *Aeromonas hydrophila*. *Fish* and *Shellfish Immunology*, 20, 263-273. Doi: 10.1016/j.fsi.2005.04.006
- Rashidian, G., Boldaji, J.T., Rainis,
 S., Prokić, M.D. and Faggio, C.,
 2021. Oregano (*Origanum vulgare*)
 extract enhances zebrafish (*Danio rerio*) growth performance, serum

and mucus innate immune responses and resistance against *Aeromonas hydrophila* challenge. *Animals*, 11, 299. Doi: 10.3390/ani11020299.

- Sahu, S., Das, B.K., Mishra, B.K., Pradhan, J. and Sarangi, N., 2007. Effect of Allium sativum on the immunity and survival of Labeo rohita infected with Aeromonas hydrophila. Journal of Applied Ichthyology, 23, 80-86. Doi: 10.1111/j.1439-0426.2006.00785.x
- Saxby, A., Adams, L., Snellgrove, D.,
 Wilson, R.W. and Sloman, K.A.,
 2010. The effect of group size on the behaviour and welfare of four fish species commonly kept in home aquaria. *Applied Animal Behaviour Science*, 125, 195-205. Doi: 10.1016/j.applanim.2010.04.008
- Schwaiger, J., Ferling, H., Mallow,
 U., Wintermayr, H. and Negele,
 R.D., 2004. Toxic effects of the nonsteroidal anti-inflammatory drug diclofenac: Part I: histopathological alterations and bioaccumulation in rainbow trout. *Aquatic Toxicology*, 68, 141-150. Doi: 10.1016/j.aquatox.2004.03.014.
- Slater, M., D'Abramo, L. and Engle, C.R., 2018. Aquaculture research priorities for the next decade: a global perspective. *Journal of the World Aquaculture Society*, 49, 3-6. Doi: 10.1111/jwas.12503
- Soares, B.V., Neves, L.R., Ferreira, D.O., Oliveira, M.S.B., Chaves, F.C.M., Chagas, E.C., Gonçalves, R.A. and Tavares-Dias, M., 2017. Antiparasitic activity, histopathology and physiology of *Colossoma*

macropomum (tambaqui) exposed to the essential oil of *Lippia sidoides* (Verbenaceae). *Veterinary*

Parasitology, 234, 49-56. Doi: 10.1016/j.vetpar.2016.12.012

- Tan, J.R., Chakravarthi, S., Judson, J.P.. Haleagrahara. N. and Segarra, I., 2013. Potential protective effect of sunitinib after administration of diclofenac: biochemical and histopathological drug-drug interaction assessment in mouse model. Naunvnа Schmiedeberg's Archives of Pharmacology, 386, 619-633. Doi: 10.1007/s00210-013-0861-4
- Triebskorn, R., Casper, H., Heyd, A., Eikemper, R., Köhler, H.R. and Schwaiger, J., 2004. Toxic effects of the non-steroidal antiinflammatory drug diclofenac: Part II. Cytological effects in liver, kidney, gills and intestine of rainbow trout (Oncorhynchus mykiss). Aquatic Toxicology, 68, 151-166. Doi: 10.1016/j.aquatox.2004.03.015.
- Whitfield-Cargile, C.M., Cohen, N.D., Chapkin, R.S., Weeks, B.R., Davidson, L.A., Goldsby, J.S., Hunt, C.L., Steinmeyer, S.H., Menon, R., Suchodolski, J.S. and Jayaraman, 2016. A., The microbiota-derived metabolite indole decreases mucosal inflammation and injury in a murine model of NSAID enteropathy. Gut Microbes, 7, 246-261. Doi:

10.1080/19490976.2016.1156827.

Wood, C.M., 2017. Toxic responses of the gill. In Target organ toxicity in marine and freshwater teleosts. *CRC* *Press*, 89, 1-89. Doi: 10.1201/9781315109244-1

Xu, C., Niu, L., Guo, H., Sun, X., Chen, L., Tu, W., Dai, Q., Ye, J., Liu, W. and Liu, J., 2019. Longterm exposure to the non-steroidal anti-inflammatory drug (NSAID) naproxen causes thyroid disruption in zebrafish at environmentally relevant concentrations. *Science of the Total Environment*, 676, 387-395. Doi:

10.1016/j.scitotenv.2019.04.323.

- Zenker, A., Cicero, M.R., Prestinaci, F., Bottoni, P. and Carere, M., 2014. Bioaccumulation and biomagnification potential of pharmaceuticals with a focus to the environment. Journal aquatic of Environmental Management, 133, 378-387. Doi: 10.1016/j.jenvman.2013.12.017.
- Zhang, R., Wang, X.W., Liu, L.L.,
 Cao, Y.C. and Zhu, H., 2020.
 Dietary oregano essential oil improved the immune response, activity of digestive enzymes, and intestinal microbiota of the koi carp, *Cyprinus carpio. Aquaculture*, 518, 734781.
 Doi: 10.1016/j.aquaculture.2019.734781
- Zheng, Z.L., Tan, J.Y., Liu, H.Y., Zhou, X.H., Xiang, X. and Wang, K.Y., 2009. Evaluation of oregano essential oil (*Origanum heracleoticum* L.) on growth, antioxidant effect and resistance against *Aeromonas hydrophila* in channel catfish (*Ictalurus punctatus*). *Aquaculture*, 292, 214-218. Doi: 10.1016/j.aquaculture.2009.04.025